

#### © Turkish Society of Radiology 2019

## INTERVENTIONAL RADIOLOGY

REVIEW

# Avoiding peripheral nerve injury in arterial interventions

Frank Kuo 💿 Jonathan Park Kira Chow D Alice Chen Matthew K. Walsworth

From the Department of Radiology (F.K., J.P., K.C., A.C., M.K.W. 🖂 Matthew.Walsworth@va.gov), UCLA Medical Center, David Geffen School of Medicine at UCLA, Los Angeles, CA, USA; Department of Radiology (J.P., K.C., A.C., M.K.W.), VA Greater Los Angeles Healthcare System, Los Angeles, CA, USA.

Received 10 July 2018; revision requested 06 August 2018; last revision received 12 February 2019; accepted 13 February 2019.

Published online 10 July 2019.

DOI 10.5152/dir.2019.18296

### ABSTRACT

Although peripheral nerve injuries secondary to angiography and endovascular interventions are uncommon and usually not permanent, they can result in significant functional impairment. Most arteries used in access for angiography and endovascular therapies lie in close proximity to a nerve. The nerve may be injured by needle puncture, or by compression from hematoma, pseudoaneurysm, hemostasis devices, or by manual compression with incidence in literature ranging from as low as 0.04% for femoral access in a large retrospective study to 9% for brachial and axillary access. Given the increasing frequency of endovascular arterial procedures and the increasing use of nontraditional access points, it is important that the interventionalist have a working knowledge of peripheral nerve anatomy and function as it relates to relevant arterial access sites to avoid injury.

Ithough peripheral nerve injuries secondary to angiography and endovascular interventions are uncommon and usually are not permanent, they can result in significant functional impairment. Most arteries used in access for angiography and endovascular therapies lie in close proximity to a nerve. The paired nerve may be injured by needle puncture, or by compression from hematoma, pseudoaneurysm, hemostasis devices, or manual pressure.

Nerve injuries have been reported most frequently with axillary and brachial arterial access due to the anatomic proximity of the vessels and nerves at this location in combination with anatomic challenges for hemostasis. Given the higher rate of complications, axillary and brachial arterial access is typically reserved for situations where the interventionalist needs upper extremity arterial access, but the radial or ulnar arteries are not options due to anatomic or other factors. Subclavian arterial access is rarely used owing to high complication rates due to hemostasis challenges as it traverses the thoracic inlet (1). Femoral nerve injury, associated with common femoral artery access, is the second most frequently encountered. This is likely due to the high frequency of use of this access site in combination with the proximity of the femoral nerve just lateral to the common femoral artery in the femoral triangle.

It has been suggested that nerve injuries related to angiography may be under-reported due to delayed onset of symptoms, their impermanent nature, lack of recognition, or reluctance of operators to report complications (2-5).

Given the increasing frequency of endovascular arterial procedures and the increasing use of non-traditional access points, it is important that interventionalists have a working knowledge of peripheral nerve anatomy and function as it relates to arterial access sites.

# **Upper limb**

### **Radial arterv**

Radial artery access has gained popularity as a safe and technically useful technique, particularly for coronary, upper limb, mesenteric, renal, and neurovascular interventions since it has been associated with a lower incidence of major access site related complications compared to the traditional transfemoral approach (6-9). Although transient sensory im-

You may cite this article as: Kuo F, Park J, Chow K, Chen A, Walsworth MK. Avoiding peripheral nerve injury in arterial interventions. Diagn Interv Radiol 2019; 25:380-391.

pairment with radial artery access at the wrist has been reported, it is extremely rare likely due to the low incidence of pseudoaneurysms and hematomas which have reported incidence of 0.1%-1% as the superficial nature of the radial artery allows for easy access site management (10-14). Minor digital numbness has been reported from median or superficial radial nerve injury (9, 15). The median nerve is nearest in proximity to the radial artery but is contained in the carpal tunnel several centimeters in the ulnar direction (Fig. 1). The superficial branch of the radial nerve is several centimeters dorsal-lateral and has already splayed into small cutaneous branches at the level of the wrist (Table 1). The use of pneumatic compression devices such as the TR band (Terumo Interventional Systems) allow for non-occlusive hemostasis and helps to minimize radial access complications (16-18). However, too tight application of such devices could theoretically compress the superficial radial or median nerve and may be one explanation in the reported cases of nerve injury.

Rare cases of complex regional pain syndrome, a disorder of the extremities also known as reflex sympathetic dystrophy, characterized by allodynia, swelling, range of motion limitation, and vasomotor disturbances have been reported and eventually resolved in the setting of transradial access (19–21). However, this entity is not thought to be related to injury to a specific neural structure in the region.

### **Ulnar artery**

Although ulnar arterial access is less commonly performed than radial, there are instances where it may be useful. Such instances may include upper limb, coronary, neurointerventional, mesenteric, or renal arterial procedures when radial or common femoral arterial access is technically difficult or inadequate. The ulnar artery is closely related to the ulnar nerve at the wrist with the artery slightly radial and superficial to the nerve (Fig. 2). Both pass through the canal of de Guyon at the wrist, bordered superficially by the palmar carpal ligament and deeply by the flexor retinaculum. Despite this close relationship, ulnar nerve injury with ulnar artery access is exceedingly rare (22-25).

Ulnar nerve injury at the wrist causes impairment of the hypothenar and most of the intrinsic hand muscles (the interosseous muscles, 3<sup>rd</sup> and 4<sup>th</sup> lumbricals, and the adductor pollicis). Sensory impairment involves the hypothenar aspect of the palm, the small finger, and ulnar side of the ring finger. These impairments are functionally significant, particularly given the importance of the intrinsic hand muscle function (Table 1).

### Brachial/ axillary artery

Axillary arterial access was once commonly performed by angiographers. Although it is sometimes necessary to use brachial or axillary arterial access, particu-

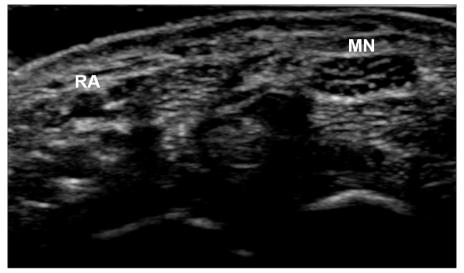

Figure 1. Grayscale ultrasound image of the radial artery (RA) and median nerve (MN) at the wrist.

## Main points

- Nerve injuries associated with angiography and endovascular interventions are rare and usually transient but may result in significant functional impairment and are largely avoidable.
- Nerve injuries more often result from hematoma and pseudoaneurysm formation. Less commonly they may result from direct needle puncture or external/manual compression.
- Knowledge of the relative risks of various access sites, relevant anatomy, employment of ultrasound-guided access, and thorough attention to achieving hemostasis can minimize the risks.
- Nerve injuries are most frequently reported with axillary and brachial arterial access due to the anatomic proximity of the vessels and nerves at this location in combination with anatomic challenges for hemostasis.

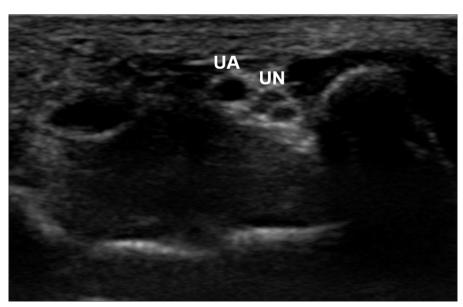

Figure 2. Grayscale ultrasound image of the ulnar artery (UA) and ulnar nerve (UN) at the wrist.

Access site	Possible nerve injury	Muscles involved	Motor impairment
Jlnar artery – wrist	Ulnar nerve	Abductor digiti minimi	Small finger flexion/ abduction
		Flexor digiti minimi	All MCP joint abduction/ adduction
		Interosseous muscles	MCP joint flexion with IP joint extension
		Lumbricales 3 and 4	(small and ring fingers)
Brachial or axillary artery	Median nerve (variable impairment depending on relationship of injury to site motor branches)	Hand:	
		Opponens pollicis	Thumb abduction/ flexion/ opposition
		Abductor pollicis brevis	
		Flexor pollicis brevis	MCP joint flexion with IP joint extension (index and middle fingers)
		Lumbricales 1 and 2	(
		Palmaris brevis	
		Forearm:	
		Pronator teres	Forearm pronation
		Pronator quadratus*	Wrist flexion/ radial deviation
		Flexor carpi radialis Palmaris longus	MCP and PIP joint flexion DIP joint flexion (index and middle fingers)
		Flexor digitorum superficialis	Dir John hexion (index and middle ingers)
		Flexor digitorum profundus (index and	
		middle fingers)*	
		Flexor pollicis longus*	Thumb IP joint flexion
	Ulnar nerve (variable impairment depending on relationship of injury to site motor branches)	Hand: See ulnar nerve involvement from injury at the wrist	Hand: See ulnar nerve involvement from injury at the wrist
		Forearm:	
		Flexor carpi ulnaris	Wrist flexion/ ulnar deviation
		Flexor digitorum profundus (ring and small finger)	DIP joint flexion (ring and small fingers)
	Radial nerve (variable impairment depending on relationship of injury to site motor branches)	Upper arm:	
		Triceps	Elbow extension
		Anconeus	
		Brachioradialis	Elbow flexion
		Brachialis**	
		Extensor carpi radialis longus	Wrist extension
		Extensor carpi radialis brevis	
		Extensor carpi ulnaris	
		Supinator	Forearm supination
		Abductor pollicis longus	Thumb abduction/ extension
		Extensor pollicis longus	
		Extensor pollicis brevis	
		Extensor indicis	MCP joint extension of all digits
		Extensor digitorum communis	
		Extensor digiti minimi	

\*Branches of the anterior interosseous nerve. \*\*Brachialis shares innervation from the radial and musculocutaneous nerves.

Table 1. Motor deficits associated with upper extremity peripheral nerve injuries (cont'd)				
Access site	Possible nerve injury	Muscles involved	Motor impairment	
	Musculocutaneous nerve (variable impairment depending on relationship of injury to site motor branches)	Upper arm:		
		Coracobrachialis	Shoulder flexion	
		Biceps brachii	Shoulder flexion, elbow flexion, supination	
		Brachialis**	Elbow flexion	
Subclavian artery	Brachial supplying the lower trunk, medial cord and components of the posterior cord. Ultimately impairing C8-T1 dominant components of the median, ulnar, radial, and medial pectoral nerves	Pectoralis major		
		Pectoralis minor		
		Median and ulnar muscle impairments as described with brachial/ axillary involvement except with sparing of the Pronator teres,	Shoulder flexion and adduction	
		Flexor carpi radialis, and Palmaris longus	Scapular protraction and depression	
		Radial nerve components: Abductor and extensor pollicis longus	Thumb abduction and extension	
		Less weakness involving the extensor digitorum communis, extensor indicis, and extensor digiti minimi	Extension of the metacarpophalangeal joints of the lesser 4 digits	

\*Branches of the anterior interosseous nerve.

\*\*Brachialis shares innervation from the radial and musculocutaneous nerves.

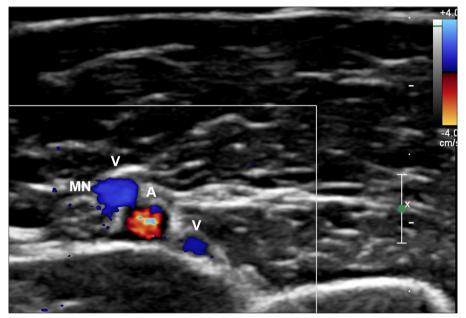

Figure 3. Color doppler ultrasound image of the brachial artery (A), paired brachial veins (V), and median nerve (MN) above the elbow.

larly when common femoral or radial access is inadequate or technically challenging, these access points have demonstrated significantly higher neurologic complications compared to other access sites (Table 1), with a reported incidence as high as 9% (2, 4). Arterial cutdown is sometimes necessary when the artery is too small and/or for placement of large sheaths; moreover, cutdown is associated with lower complication rates for brachial and axillary access site hematoma with reported complication rates ranging from 0%–4.1% (26–28).

From the axilla to just above the elbow, the medial brachial fascial compartment (MBFC) is formed by a thick brachial fascia covering a thin, axillary sheath which contains the axillary and brachial vessels (Fig. 3) as well as the median and ulnar nerves. These anatomic factors make hemostasis challenging and nerve injury more likely. Median nerve injury occurs more frequently than ulnar nerve injury. Although the radial and musculocutaneous nerves exit the compartment well proximal to the location of axillary arterial access, there have also been reports of injury involving these nerves. Furthermore, it appears that brachial artery access is similarly risky to axillary access because the anatomy of the MBFC still allows hematoma to form within the compartment and to compress the nerves (3-5, 29-31). Paradoxically, it appears that the size of hematoma does not correlate well with the severity of nerve injury (4, 5). Although brachial artery access with placement of a sheathless 4F catheter is relatively safe, this essentially limits the operator to diagnostic angiography without intervention from this access point. Additionally, brachial artery access complications may be reduced with the off-label employment of the Angioseal (St. Jude Medical) device in adequately sized vessels. Smaller studies support the off-label use of multiple other closure devices, including Perclose and StarClose (Abbott Laboratories) (32, 33).

Injury to the median nerve in the axillary/ brachial region results in motor impairment (Table 1) of nearly the entire anterior compartment of the forearm (sparing only the two ulnar innervated muscles: flexor carpi ulnaris and flexor digitorum profundus branches supplying the small and ring fingers). Additionally, the thenar muscles of the hand and 1<sup>st</sup> and 2<sup>nd</sup> lumbricals will be

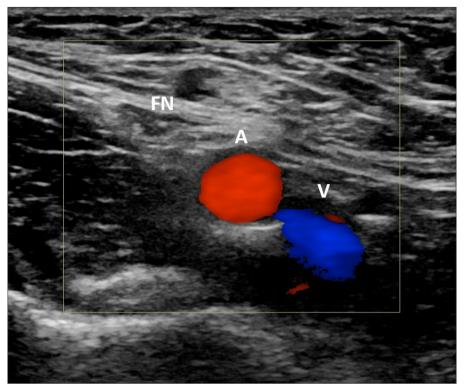

**Figure 4.** Color Doppler image of the femoral triangle structures from lateral to medial: femoral nerve (FN), common femoral artery (A), and common femoral vein (V).

weak. Motor examination will demonstrate weakness in wrist and finger flexion, pronation, and thumb opposition and flexion. Sensory impairment will include much of the palmar surface of the hand (with sparing over the hypothenar region) as well as the thumb, index finger, middle finger, and radial half of the ring finger.

Injury to the ulnar nerve in the axillary/ brachial region results in the same motor deficits described previously with injury at the wrist (Table 1), in addition to motor impairment of the flexor carpi ulnaris and flexor digitorum profundus branches supplying the small and ring fingers. The sensory deficits will also be the same with the addition of sensory impairment involving the posterior aspect of the ulnar side of the hand owing to involvement of sensory fibers supplying the dorsal ulnar cutaneous nerve.

Injury to the radial nerve in the axillary/ brachial region results in impairment of the muscles of the entire posterior compartment of the forearm (Table 1). Motor exam will demonstrate weakness in supination, wrist extension and extension of the digits. There may also be subtle weakness of elbow flexion due to involvement of the brachioradialis and dual innervation of the brachialis by the radial and musculocutaeous nerves. If the nerve is injured far proximally, the triceps and anconeus will also be affected, yielding weakness in elbow extension. Sensory impairment will include the posterior, radial aspect of the hand, posterior forearm, and possibly the posterior arm.

Injury to the musculocutaneous nerve in the axillary/ brachial region results in weakness in elbow flexion and forearm supination due to impairment in the biceps brachii and brachialis (Table 1). If the nerve is injured proximally enough, there may be weakness of shoulder flexion due to involvement of both the coracobrachialis and biceps brachii. Additionally, the terminal sensory branch of the musculocutaneous nerve, the lateral antebrachial cutaneous nerve, may yield sensory impairment in the anterior-radial aspect of the forearm.

#### Subclavian

Subclavian arterial access is rarely used. Although it has been used for transcatheter aortic valve replacement, endoluminal therapy and angiography when other access could not be obtained, it is typically avoided as hemostasis may be challenging and surgical repair may be complex (1, 34). Similar to axillary and brachial access, cutdown has been shown to reduce complications (35, 36). The artery is accessed infraclavicularly and visualization of the artery with ultrasound and bony landmarks with fluoroscopy can be helpful.

The subclavian artery is not enclosed within a fascial sheath with the accompanying nerves theoretically decreasing nerve injuries from small sheath hematomas (37, 38). However, the close anatomic relationship between brachial plexus and subclavian artery in the thoracic inlet can result in pseudoaneurysm and hematoma compression injury to the brachial plexus (39-42). The brachial plexus is formed by the lower four cervical nerves and first thoracic nerve (C5, C6, C7, C8, and T1). This network of nerves is divided into five roots, three trunks, six divisions, three cords, and five branches. The subclavian artery lies in close proximity to the roots and trunks in particular the C8 and T1 nerve root and inferior trunk. C8 and T1 contributes mostly to the medial cord, which forms the ulnar nerve, medial brachial and antebrachial cutaneous nerves, medial pectoral nerve, lower trunk and medial cord contributions to the median nerve, and the posterior cord contributions to the radial nerve. Hence neurologic symptoms from subclavian access would most likely involve these nerves. Functionally, injury to the inferior trunk can result in sensory impairment in the skin of the arm and forearm, inability to completely contract the pectoralis muscles (partial contraction would occur due to innervation from the lateral pectoral nerve), and most prominent impairment in the hand. Since the intrinsic hand muscles are all innervated via the C8-T1 lower trunk/ medial cord components of the median and ulnar nerves, the thenar muscles, hypothenar, lumbricales, and interosseous muscles of the hand would all be weak. Additionally, C8-T1/lower trunk/posterior or medial cord dominant median, radial, and ulnar innervated muscles of the forearm would also be impaired such as the flexor digitorum profundus and superficialis, flexor carpi ulnaris, and extensor and abductor pollicis longus.

# Lower limb

### **Common femoral artery**

Common femoral access is performed most frequently for arterial interventions. Despite the close proximity of the femoral nerve just lateral to the common femoral artery in the femoral triangle (Fig. 4), nerve injury at this location is uncommon, likely from a combination of factors including interventionalists' familiarity with the regional anatomy, use of ultrasound guidance allowing for avoidance of nerves, and the recognized morbidity associated with access site complications have emphasized proper access site management to reduce vascular complications which often are the culprits of neurologic symptoms (43-46). One large study in the United States pooling Nationwide Inpatient Sample data from 2002 to 2010 showed a femoral nerve injury incidence of 3.8 per 100,000 procedures, though there may be underestimation of actual occurrence from under-reporting and other variables (47). Another study by

Kent et al. (48) reported a 0.2% incidence of femoral neuropathy. Furthermore, complications are reduced when ultrasound guided access is performed (45). However, femoral nerve injury has been reported secondary to hematoma, pseudoaneurysm, or via injury during cannulation (43, 49–51).

Injury to the common femoral nerve at this location causes weakness of the quadriceps muscles (Table 2). Sensory impairment involves the anterior-medial thigh and medial calf, owing to involvement of the anterior femoral cutaneous and saphenous nerves (52–54). Femoral neuralgia is generally characterized by post-procedural groin pain radiating down the anteromedial thigh (anterior femoral cutaneous nerve)

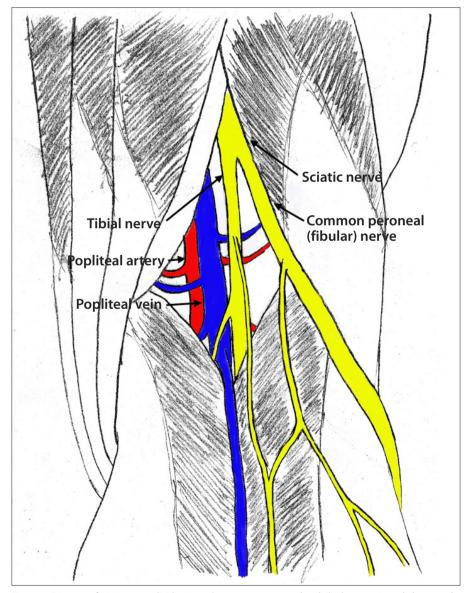

**Figure 5.** Diagram of sciatic nerve dividing into the common peroneal and tibial nerves. A medial approach is used to avoid the nerve and vein. Popliteal artery is accessed at the P2 segment shown in figure.

with hyperesthesia. Sparing of the motor components of the femoral nerve in femoral neuralgia is likely explained by the deeper and safer anatomic course of the motor fibers (43). Prognosis of femoral neuralgia can range from near complete resolution to chronic pain requiring pain clinic visits and/ or physical therapy (43, 49–51).

Percutaneous vascular closure devices (VCD) such as Angio-Seal® (St. Jude Medical), Perclose® (Abbott Vascular) are most commonly used at the common femoral arteriotomy site and have been shown to achieve rapid hemostasis leading to early mobilization and discharge (55). Despite the advantages, device failure rates range from 1.5% to 20% in contemporary studies (56). Overall, literature suggests that VCDs are safe and effective, but equivocal complication rates compared to manual compression range from better to worse (55, 57-63). Nerve damage associated with vascular closure device occurs when the patient tolerated the procedure well until closure device deployment or there is failure of deployment with one study reporting a 5.4 fold increase risk of groin bleeding, hematoma, pseudoaneurysms that can result in nerve injury (52, 56). In one report, the patient's pain and localized hypoesthesia were suspicious for injury and/ or entrapment of the anterior cutaneous branches of the femoral nerve by the Angio-Seal collagen plug (52). In addition, VCDs may provide interventionalists with a false sense of security and decreased vigilance for the sequelae of bleeding complications. Studies have shown increased risk of groin bleeding, hematoma, pseudoaneurysms from failed VCD deployment (52, 56, 64-66).

### **Popliteal artery**

Popliteal artery access has gained popularity in lower extremity interventions in recent years, especially when anterograde access to treat superficial femoral artery disease is unsuccessful. Operators should be aware of the important anatomy in this region. Most commonly the sciatic nerve divides into the tibial nerve and common peroneal nerve in the popliteal fossa (Fig. 5), although the sciatic nerve may divide further proximally. Although somewhat variable, the popliteal artery is positioned anterior to the popliteal vein and anteromedial to the tibial nerve (Fig. 6). The common peroneal nerve courses further laterally in the popliteal fossa. Popliteal artery is accessed at the P2 segment (extending from prox-

Table 2. Motor deficits associated with lower extremity peripheral nerve injuries				
Access site	Possible nerve injury	Muscles involved	Motor impairment	
Common femoral artery	Femoral nerve (variable impairment depending on relationship of injury to site motor branches)	Quadriceps	Knee extension	
		Pectineus	Hip flexion	
	to site motor signetics;	Sartorius		
Popliteal artery	Tibial nerve (variable impairment depending on relationship of injury to site motor branches)	Foot:		
		Flexor hallucis brevis	Flexion of all digits	
		Flexor digitorum brevis		
		Quadratus plantae		
		Abductor hallucis	Abduction/ Adduction of all digits	
		Adductor hallucis		
		Abductor digiti minimi		
		Interossei	IP joint extension with MCP joint flexion	
		Lumbricals		
		Leg:	Plantar flexion	
		Gastrocnemius	Flexion of all digits	
		Soleus		
		Tibialis posterior		
		Flexor hallucis longus		
		Flexor digitorum longus		
	Common peroneal nerve	Foot:		
		Extensor digitorum brevis	Extension of all digits	
		Extensor hallucis brevis	Extension of all digits	
		Leg:		
		Tibialis anterior		
		Extensor digitorum longus	Ankle dorsiflexion	
		Extensor digitorum brevis		
		Peroneus longus		
		Peroneus brevis	Ankle eversion	
Posterior tibial artery- ankle/ foot	Tibial nerve	As listed in the foot related to posterior tibial nerve		
Anterior tibial artery/ Dorsalis pedis-ankle/ foot	Deep peroneal nerve	As listed in foot related to common peroneal nerve		
IP, interphalangeal; MCP, metacarpophalangeal.				

imal part of patella to center of knee joint space) via a media approach to avoid the nerve and vein (Fig. 5). Despite the close anatomic proximity of the nerves to the artery, nerve injuries from popliteal access are rare as ultrasound guidance allows for avoidance of the associated nerves (46, 67–69). In addition, antegrade balloon occlusion can be used to help obtain hemostasis at the popliteal access site once a lesion has been traversed in a retrograde fashion; when the lesion cannot be traversed retrograde, the relatively low pressure of the popliteal artery distal to the proximal occlusion helps maintain hemostasis during compression. The tibial nerve courses through the mid portion of the popliteal fossa into the deep posterior compartment of the leg, whereas the common peroneal nerve courses laterally in the popliteal fossa to wrap laterally around the fibular neck where it divides into the deep and superficial peroneal nerve branches.

Injury of the tibial nerve in the popliteal fossa will affect the motor function of the muscles of the posterior compartments of the leg and plantar foot (Table 2). Therefore, there will be weakness in plantar flexion, ankle inversion, and toe flexion. Sensory impairment will involve the plantar aspect of the foot. Injury of the common peroneal nerve at the popliteal fossa will affect motor function of the muscles of the anterior and lateral compartments of the leg as well as the dorsal foot (Table 2). Therefore, weakness of ankle dorsiflexion ("drop foot" during gait), ankle eversion, and toe extension may be present. Sensory impairment will involve the dorsal foot and ankle and first webspace (Table 2).

### **Posterior tibial artery**

Since Botti et al. (70) described recanalization of tibial arteries using retrograde access, these techniques have gained increasing popularity. When performing posterior

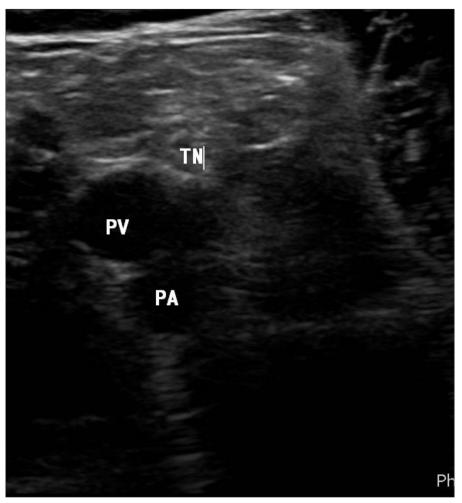

**Figure 6.** Grayscale ultrasound image demonstrating the tibial nerve (TN) posterior laterally, popliteal vein (PV), and popliteal artery (PA). The common peroneal nerve is further lateral and not included on this image.

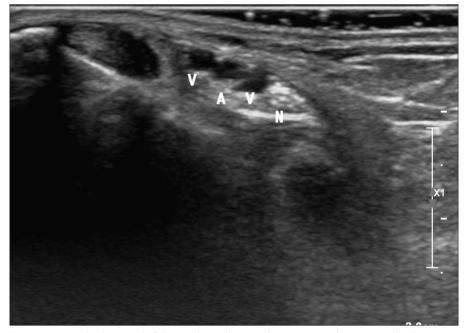

Figure 7. Grayscale ultrasound of the tarsal tunnel region demonstrating the posterior tibial artery (A) with paired veins (V) and the tibial nerve (N) medially.

tibial artery access at the ankle, operators should be aware that the posterior tibial artery lies just medial to the tibial nerve in the region of the tarsal tunnel (Fig. 7). Despite this close proximity, we are unaware of any reported cases of tibial nerve injury from posterior tibial artery access.

As it courses distally into the foot, the tibial nerve divides into the medial and lateral plantar nerves and supplies the muscles and skin of the plantar foot. Therefore, injury of the tibial nerve at this location may cause weakness of toe flexion and impaired sensation on the plantar foot (Table 2).

### Dorsalis pedis/ anterior tibial artery

Dorsalis pedis or anterior tibial arterial access at the ankle has also gained popularity in recent years. Nerve injury from access at this location is exceedingly unlikely as the deep peroneal nerve has already given off all except the most distal of its motor branches in the anterior compartment. A tiny caliber deep peroneal nerve at this location only contains motor fibers to the extensor digitorum brevis and extensor hallucis brevis on the dorsal foot and a sensory branch to the first webspace. In the unlikely event of an injury at this location, the functional impairment would be miniscule owing to the redundant function of the extensor digitorum longus and extensor hallucis longus, which would remain intact (Table 2).

# Treatment

Nerve injuries may result from direct needle puncture, compression from hematoma, pseudoaneurysm, manual compression, or compression device use. Most commonly, they are the result of hematoma with or without pseudoaneurysm formation. The hematoma may compress the adjacent nerve(s) directly or by raising the pressure within a confined anatomic compartment and causing compartment syndrome in its most severe form.

Hematoma is usually treated with manual compression to stop the site of extravasation. Vascular Quality Initiative classifies access site hematomas with or without pseudoaneurysms into four types: minor without treatment, moderate necessitating blood transfusion, moderate necessitating thrombin injection, or major requiring a surgical procedure (71). Surgical repair may be necessary when minimally invasive techniques are unsuccessful (27, 72, 73). In the event of compartment syndrome, fasciotomy is required to relieve the pressure.

Table 3. Different nerve injury types and treatment		
Type/etiology of nerve injury	Treatment options	
Hematoma	Observation (if hemostasis is achieved)	
	Manual or ultrasound-guided compression for hemostasis	
	Endovascular means to achieve hemostasis (embolization or stent-graft if feasible/ appropriate)	
	Surgical evacuation/ repair	
Pseudoaneurysm	Ultrasound-guided compression	
	Ultrasound-guided thrombin injection	
	Endovascular management (embolization and stent-graft placement if feasible/ appropriate)	
	Surgical repair	
Compartment syndrome	Fasciotomy	
Neuralgia (i.e., femoral neuralgia)	Observation	
	Physical therapy	
	Nerve block	
	Analgesic and pain medications	
Palsies (i.e., brachial palsy)	Early surgical intervention for decompression	
	Physical therapy	
Regional complex pain syndrome	Physical therapy	
	Psychotherapy	
	Medications such as opioids, tricyclic antidepressants, anticonvulsants	
	Sympathetic nerve block	
	Surgical sympathectomy	

Pseudoaneurysm is a false aneurysm contained by fewer than all the layers of the vessel wall. Treatment of pseudoaneurysms have evolved from the traditional surgical option to a less invasive approach including ultrasound-guided compression at the pseudoaneurysm, ultrasound-guided percutaneous thrombin injection, and endovascular management such as embolization or stent-graft placement when feasible (74-81). Very rarely is surgical neck ligation repair necessary. Most of the literature for treatment of pseudoaneurysm is based on the more traditional femoral artery access site; however, compression, thrombin injection, endovascular management have been shown to be successful in upper extremity pseudoaneurysms (82-89). In cases of radial access, successful treatment of pseudoaneurysms via compression with the Terumo TR Band™ (Terumo Medical Corporation) has also been successfully demonstrated (90).

In the setting of upper extremity access complicated by nerve injury, an aggressive approach is advocated as surgical evacuation of compressive hematoma within 48 hours yields improvement in nearly all patients whereas delaying surgery beyond 48 hours yields improvement in only about half of patients (91-93). Complex regional pain syndrome has been encountered rarely after arterial access. Management is multidisciplinary and may necessitate consultation with pain management, rehabilitation, and mental health specialists. Sympathetic nerve block has been shown to alleviate symptoms in complex regional pain syndrome to a significant degree in reported cases associated with transarterial access (19, 20).

The different types/etiologies of nerve injuries and their treatments are summarized in Table 3.

# Conclusion

Although nerve injuries associated with angiography and endovascular interventions are rare, they may result in significant functional impairment and are largely avoidable. Nerve injuries may result from direct needle puncture, compression from hematoma, pseudoaneurysm, manual compression, or compression device use, with hematoma being the most common cause.

The severity of nerve injury is multifactorial and varies from transient paresthesia and/or pain to severe, prolonged disability. When nerve injury persists, key emphasis to patients should be time and reassurance; in addition, multidisciplinary evaluation and treatment is appropriate and may necessitate involvement of specialists in pain management, neurology, and rehabilitation (43). Fortunately, vascular access related peripheral nerve symptoms are most often transient and relatively minor. In terms of prevention, understanding the anatomical relationship between the arteries and nerves will decrease the possibility of nerve injury. Ultrasound guidance allows for proper visualization of the access needle and its trajectory to avoid nearby nerves (44, 45, 67). Using a smaller sheath when technically feasible diminishes the risk of vascular complications and subsequent neurologic injury (10, 15, 94-96). Utilizing smaller access needle selection may be preferred, particularly for difficult access or inexperienced operators as increased needle size is associated with increased frequency of intraneural hematoma causing neurologic deficits (97–99). A good understanding of nerve and vessel anatomic relationships can also help prevent direct compression of the nerve itself; there are very few reported cases of nerve injury from direct compression likely due to the relatively short duration of manual compression, rarity of the injury, the transient nature of most such nerve injuries, under-recognition, and under-reporting. One tangentially relevant case report showed manual compression that resulted in nerve injury resolved after cessation of compression (100).

As most nerve injuries are associated with pseudoaneurysms and hematomas, proper access, hemostasis, and periprocedural care are the mainstay of prevention. Manual compression has been accepted as the gold standard for access site hemostasis. In the event of vascular complications, close monitoring and early/proper treatment of pseudoaneurysms and hematomas, before they expand to large sizes, are essential to reduce risk of nerve injury and other morbidity and mortality. Though not always feasible, making sure the patient is in optimal health with good control of underlying disease decreases the risks of vascular complications. Diabetes, hypertension, and infection are some common entities that increase the risk of pseudoaneurysm and hematoma formation (101, 102).

Knowledge of the relative risks of various access sites, relevant anatomy, employment of ultrasound-guided access, and thorough attention to achieving hemostasis can minimize the risks. Although rare, neurologic complications ranging from mild transient sensory to disabling motor neuropathies can be avoided.

#### **Conflict of interest disclosure**

The authors declared no conflicts of interest.

### References

- Caceres M, Braud R, Roselli EE. The axillary/ subclavian artery access route for transcatheter aortic valve replacement: a systematic review of the literature. Ann Thorac Surg 2012; 93:1013–1018. [CrossRef]
- Hessel SJ, Sequeira JC. Femoral artery catheterization and vessel tortuosity. Cardiovasc Interv Radiol 1981; 4:80–82. [CrossRef]
- Kennedy AM, Grocott M, Schwartz MS, Modarres H, Scott M, Schon F. Median nerve injury: an underrecognised complication of brachial artery cardiac catheterisation? J Neurol Neurosurg Psychiatry 1997; 63:542– 546. [CrossRef]
- Smith DC, Mitchell DA, Peterson GW, Will AD, Mera SS, Smith LL. Medial brachial fascial compartment syndrome: anatomic basis of neuropathy after transaxillary arteriography. Radiology 1989; 173:149–154. [CrossRef]
- Tsao BE, Wilbourn AJ. The medial brachial fascial compartment syndrome following axillary arteriography. Neurology 2003; 61:1037–1041. [CrossRef]
- Agostoni P, Biondi-Zoccai GG, de Benedictis ML, et al. Radial versus femoral approach for percutaneous coronary diagnostic and interventional procedures; Systematic overview and meta-analysis of randomized trials. J Am Coll Cardiol 2004; 44:349–356. [CrossRef]
- Bhat T, Teli S, Bhat H, et al. Access-site complications and their management during transradial cardiac catheterization. Expert Rev Cardiovasc Ther 2012; 10:627–634. [CrossRef]
- Jolly SS, Amlani S, Hamon M, Yusuf S, Mehta SR. Radial versus femoral access for coronary angiography or intervention and the impact on major bleeding and ischemic events: a systematic review and meta-analysis of randomized trials. Am Heart J 2009; 157:132–140. [CrossRef]
- Stella PR, Kiemeneij F, Laarman GJ, Odekerken D, Slagboom T, van der Wieken R. Incidence and outcome of radial artery occlusion following transradial artery coronary angioplasty. Cathet Cardiovasc Diagn 1997; 40:156–158.
- Kanei Y, Kwan T, Nakra NC, et al. Transradial cardiac catheterization: a review of access site complications. Cathet Cardiovasc Interv 2011; 78:840–846. [CrossRef]
- Sanmartin M, Cuevas D, Moxica J, et al. Transradial cardiac catheterization in patients with coronary bypass grafts: feasibility analysis and comparison with transfemoral approach. Cathet Cardiovasc Interv 2006; 67:580–584. [CrossRef]
- Calvino-Santos RA, Vazquez-Rodriguez JM, Salgado-Fernandez J, et al. Management of iatrogenic radial artery perforation. Cathet Cardiovasc Interv 2004; 61:74–78. [CrossRef]
- Rao SV, Ou FS, Wang TY, et al. Trends in the prevalence and outcomes of radial and femoral approaches to percutaneous coronary intervention: a report from the National Cardiovascular Data Registry. JACC Cardiovasc Interv 2008; 1:379–386. [CrossRef]
- Sanmartin M, Cuevas D, Goicolea J, Ruiz-Salmeron R, Gomez M, Argibay V. Vascular complications associated with radial artery access for cardiac catheterization. Rev Esp Cardiol 2004; 57:581–584. [CrossRef]

- Jang HJ, Kim JY, Han JD, et al. Numbness after transradial cardiac catheterization: the results from a nerve conduction study of the superficial radial nerve. Korean Circ J 2016; 46:161– 168. [CrossRef]
- Cubero JM, Lombardo J, Pedrosa C, et al. Radial compression guided by mean artery pressure versus standard compression with a pneumatic device (RACOMAP). Cathet Cardiovasc Interv 2009; 73:467–472. [CrossRef]
- Pancholy S, Coppola J, Patel T, Roke-Thomas M. Prevention of radial artery occlusion-patent hemostasis evaluation trial (PROPHET study): a randomized comparison of traditional versus patency documented hemostasis after transradial catheterization. Cathet Cardiovasc Interv 2008; 72:335–340. [CrossRef]
- Gilchrist IC. Laissez-faire hemostasis and transradial injuries. Cathet Cardiovasc Interv 2009; 73:473–474. [CrossRef]
- Papadimos TJ, Hofmann JP. Radial artery thrombosis, palmar arch systolic blood velocities, and chronic regional pain syndrome 1 following transradial cardiac catheterization. Cathet Cardiovasc Interv 2002; 57:537–540. [CrossRef]
- Sasano N, Tsuda T, Sasano H, Ito S, Sobue K, Katsuya H. A case of complex regional pain syndrome type II after transradial coronary intervention. J Anesth 2004;18:310–312. [CrossRef]
- Subramanian R, White CJ, Sternbergh WC, 3rd, Ferguson DL, Gilchrist IC. Nonhealing wound resulting from a foreign-body reaction to a radial arterial sheath. Cathet Cardiovasc Interv 2003; 59:205–206. [CrossRef]
- de Andrade PB, Tebet MA, Nogueira EF, et al. Transulnar approach as an alternative access site for coronary invasive procedures after transradial approach failure. Am Heart J 2012; 164:462–467. [CrossRef]
- Hahalis G, Tsigkas G, Xanthopoulou I, et al. Transulnar compared with transradial artery approach as a default strategy for coronary procedures: a randomized trial. The Transulnar or Transradial Instead of Coronary Transfemoral Angiographies Study (the AURA of ARTEMIS Study). Circ Cardiovasc Interv 2013; 6:252–261. [CrossRef]
- Kedev S, Zafirovska B, Dharma S, Petkoska D. Safety and feasibility of transulnar catheterization when ipsilateral radial access is not available. Cathet Cardiovasc Interv 2014; 83:E51–60. [CrossRef]
- Dobson PF, Purushothaman B, Michla Y, England S, Krishnan MK, Tourret L. Delayed ulnar nerve palsy secondary to ulnar artery pseudoaneurysm distal to Guyon's canal following penetrating trauma to the hand. Ann R Coll Surg Engl 2013; 95:e75–76. [CrossRef]
- Alvarez-Tostado JA, Moise MA, Bena JF, et al. The brachial artery: a critical access for endovascular procedures. J Vasc Surg 2009; 49:378– 385. [CrossRef]
- Kret MR, Dalman RL, Kalish J, Mell M. Arterial cutdown reduces complications after brachial access for peripheral vascular intervention. J Vasc Surg 2016; 64:149–154. [CrossRef]
- Wooster M, Powell A, Back M, Illig K, Shames M. Axillary artery access as an adjunct for complex endovascular aortic repair. Ann Vasc Surg 2015; 29:1543–1547. [CrossRef]

- Treitl KM, Konig C, Reiser MF, Treitl M. Complications of transbrachial arterial access for peripheral endovascular interventions. J Endovasc Ther 2015; 22:63–70. [CrossRef]
- Lijftogt N, Cancrinus E, Hoogervorst EL, van de Mortel RH, de Vries JP. Median nerve neuropraxia by a large false brachial artery aneurysm. Vascular 2014; 22:378–380. [CrossRef]
- Chuang YM, Luo CB, Chou YH, Cheng YC, Chang CY, Chiou HJ. Sonographic diagnosis and treatment of a median nerve epineural hematoma caused by brachial artery catheterization. J Ultrasound Med 2002; 21:705–708. [CrossRef]
- Lupattelli T, Clerissi J, Clerici G, et al. The efficacy and safety of closure of brachial access using the AngioSeal closure device: experience with 161 interventions in diabetic patients with critical limb ischemia. J Vasc Surg 2008; 47:782– 788. [CrossRef]
- Sheth RA, Ganguli S. Closure of alternative vascular sites, including axillary, brachial, popliteal, and surgical grafts. Tech Vasc Interv Radiol 2015; 18:113–121. [CrossRef]
- Andros G, Harris RW, Dulawa LB, Oblath RW, Schneider PA. Subclavian artery catheterization: a new approach for endovascular procedures. JVasc Surg 1994; 20:566–576. [CrossRef]
- Modine T, Obadia JF, Choukroun E, et al. Transcutaneous aortic valve implantation using the axillary/subclavian access: feasibility and early clinical outcomes. J Thorac Cardiovasc Surg 2011; 141:487–491. [CrossRef]
- 36. Petronio AS, De Carlo M, Bedogni F, et al. Safety and efficacy of the subclavian approach for transcatheter aortic valve implantation with the CoreValve revalving system. Circ Cardiovasc Interv 2010; 3:359–366. [CrossRef]
- AbuRahma AF, Robinson PA, Boland JP, et al. Complications of arteriography in a recent series of 707 cases: factors affecting outcome. Ann Vasc Surg 1993; 7:122–129. [CrossRef]
- Hessel SJ, Adams DF, Abrams HL. Complications of angiography. Radiology 1981; 138:273–281. [CrossRef]
- Mol TN, Gupta A, Narain U. Brachial plexus compression due to subclavian artery pseudoaneurysm from internal jugular vein catheterization. Indian J Nephrol 2017; 27:148–150. [CrossRef]
- Kosmadakis G, Pappas P, Gobou A, Smirloglou D, Michail S. Severe upper extremity polyneuropathy due to inferior brachial plexus compression as a result of left subclavian artery pseudoaneurysm. Saudi J Kidney Dis Transpl 2012; 23:1028–1031. [CrossRef]
- Melas N, Saratzis A, Saratzis N, Kiskinis D. Endovascular repair of inadvertent subclavian artery perforation during cannulation for dialysis access: case report and review of the literature. Eur J Emerg Med 2009; 16:323–326. [CrossRef]
- Guilbert MC, Elkouri S, Bracco D, et al. Arterial trauma during central venous catheter insertion: Case series, review and proposed algorithm. J Vasc Surg 2008; 48:918–925. [CrossRef]
- Hallett JW, Jr., Wolk SW, Cherry KJ, Jr., Gloviczki P, Pairolero PC. The femoral neuralgia syndrome after arterial catheter trauma. J Vasc Surg 1990; 11:702–706. [CrossRef]
- Maecken T, Grau T. Ultrasound imaging in vascular access. Crit Care Med 2007; 35(Suppl 5):S178–185. [CrossRef]

- Seto AH, Abu-Fadel MS, Sparling JM, et al. Real-time ultrasound guidance facilitates femoral arterial access and reduces vascular complications: FAUST (Femoral Arterial Access With Ultrasound Trial). JACC Cardiovasc Interv 2010; 3:751–758. [CrossRef]
- Yilmaz S, Altinbas H, Senol U, Sindel T, Mete A, Luleci E. Common peroneal nerve palsy after retrograde popliteal artery puncture. Eur J Vasc Endovasc Surg 2002; 23:467–469. [CrossRef]
- El-Ghanem M, Malik AA, Azzam A, Yacoub HA, Qureshi Al, Souayah N. Occurrence of femoral nerve injury among patients undergoing transfemoral percutaneous catheterization procedures in the United States. J Vasc Interv Neurol 2017; 9:54-58.
- Kent KC, Moscucci M, Gallagher SG, DiMattia ST, Skillman JJ. Neuropathy after cardiac catheterization: incidence, clinical patterns, and long-term outcome. J Vasc Surg 1994; 19:1008–1014. [CrossRef]
- Kent KC, McArdle CR, Kennedy B, Baim DS, Anninos E, Skillman JJ. A prospective study of the clinical outcome of femoral pseudoaneurysms and arteriovenous fistulas induced by arterial puncture. J Vasc Surg 1993; 17:125–133. [CrossRef]
- Graham AN, Wilson CM, Hood JM, Barros D'Sa AA. Risk of rupture of postangiographic femoral false aneurysm. Brit J Surg 1992; 79:1022– 1025. [CrossRef]
- Hajarizadeh H, LaRosa CR, Cardullo P, Rohrer MJ, Cutler BS. Ultrasound-guided compression of iatrogenic femoral pseudoaneurysm failure, recurrence, and long-term results. J Vasc Surg 1995; 22:425–433. [CrossRef]
- Jabara B, Punch G, Ching B. Neurologic complication after use of a percutaneous vascular closure device. J Vasc Interv Radiol 2012; 23:1099–1101. [CrossRef]
- Barcin C, Kursaklioglu H, Kose S, Isik E. Transient femoral nerve palsy after diagnostic coronary angiography. Anatol J Cardiol 2009; 9:248–249.
- Kalapatapu VR, Ali AT, Masroor F, Moursi MM, Eidt JF. Techniques for managing complications of arterial closure devices. Vasc Endovasc Surg 2006; 40:399–408. [CrossRef]
- 55. Cox T, Blair L, Huntington C, Lincourt A, Sing R, Heniford BT. Systematic review of randomized controlled trials comparing manual compression to vascular closure devices for diagnostic and therapeutic arterial procedures. Surg Technol Int 2015; 27:32–44.
- Bangalore S, Arora N, Resnic FS. Vascular closure device failure: frequency and implications: a propensity-matched analysis. Circ Cardiovasc Interv 2009; 2:549–556. [CrossRef]
- Wagner SC, Gonsalves CF, Eschelman DJ, Sullivan KL, Bonn J. Complications of a percutaneous suture-mediated closure device versus manual compression for arteriotomy closure: a case-controlled study. J Vasc Interv Radiol 2003; 14:735–741. [CrossRef]
- Koreny M, Riedmuller E, Nikfardjam M, Siostrzonek P, Mullner M. Arterial puncture closing devices compared with standard manual compression after cardiac catheterization: systematic review and meta-analysis. JAMA 2004; 291:350–357. [CrossRef]
- Camenzind E, Grossholz M, Urban P, Dorsaz PA, Didier D, Meier B. Collagen application versus manual compression: a prospective randomized trial for arterial puncture site closure after coronary angioplasty. J Am Coll Cardiol 1994; 24:655–662. [CrossRef]

- Walter J, Vogl M, Holderried M, et al. Manual compression versus vascular closing device for closing access puncture site in femoral leftheart catheterization and percutaneous coronary interventions: a retrospective cross-sectional comparison of costs and effects in inpatient care. Value Health 2017; 20:769–776. [CrossRef]
- 61. Schulz-Schupke S, Helde S, Gewalt S, et al. Comparison of vascular closure devices vs manual compression after femoral artery puncture: the ISAR-CLOSURE randomized clinical trial. JAMA 2014; 312:1981–1987. [CrossRef]
- Fokkema TM, Minnee RC, Kock GA, Blomjous JG, Vahl AC, Leijdekkers VJ. Comparison of a collagen plug arterial closure device with manual compression after endovascular interventions for peripheral artery disease. J Vasc Surg 2016; 64:104–108. [CrossRef]
- Wu PJ, Dai YT, Kao HL, Chang CH, Lou MF. Access site complications following transfemoral coronary procedures: comparison between traditional compression and angioseal vascular closure devices for haemostasis. BMC Cardiovasc Disord 2015; 15:34. [CrossRef]
- Johanning JM, Franklin DP, Elmore JR, Han DC. Femoral artery infections associated with percutaneous arterial closure devices. J Vasc Surg 2001; 34:983–985. [CrossRef]
- Nehler MR, Lawrence WA, Whitehill TA, Charette SD, Jones DN, Krupski WC. latrogenic vascular injuries from percutaneous vascular suturing devices. J Vasc Surg 2001; 33:943–947. [CrossRef]
- Sprouse LR, 2nd, Botta DM, Jr., Hamilton IN, Jr. The management of peripheral vascular complications associated with the use of percutaneous suture-mediated closure devices. J Vasc Surg 2001; 33:688–693. [CrossRef]
- 67. Yilmaz S, Sindel T, Luleci E. Ultrasound-guided retrograde popliteal artery catheterization: experience in 174 consecutive patients. J Endovasc Ther 2005; 12:714–722. [CrossRef]
- Brountzos EN, Moulakakis KG, Avgerinos ED, et al. Retrograde transpopliteal approach of iliofemoral lesions. Vasc Endovasc Surg 2011; 45:646–650. [CrossRef]
- Ye M, Zhang H, Huang X, et al. Retrograde popliteal approach for challenging occlusions of the femoral-popliteal arteries. J Vasc Surg 2013; 58:84–89. [CrossRef]
- Botti CF, Jr., Ansel GM, Silver MJ, Barker BJ, South S. Percutaneous retrograde tibial access in limb salvage. J Endovasc Ther 2003; 10:614– 618.
- Ortiz D, Jahangir A, Singh M, Allaqaband S, Bajwa TK, Mewissen MW. Access site complications after peripheral vascular interventions: incidence, predictors, and outcomes. Circ Cardiovasc Interv 2014; 7:821–828. [CrossRef]
- Skagius E, Bosnjak M, Bjorck M, Steuer J, Nyman R, Wanhainen A. Percutaneous closure of large femoral artery access with Prostar XL in thoracic endovascular aortic repair. Eur J Vasc Endovasc Surg 2013; 46:558–563. [CrossRef]
- Spitzer SG, Wilbring M, Alexiou K, Stumpf J, Kappert U, Matschke K. Surgical cut-down or percutaneous access-which is best for less vascular access complications in transfemoral TAVI? Cathet Cardiovasc Interv 2016; 88:E52– 58. [CrossRef]

- Fellmeth BD, Roberts AC, Bookstein JJ, et al. Postangiographic femoral artery injuries: nonsurgical repair with US-guided compression. Radiology 1991; 178:671–675. [CrossRef]
- Morgan R, Belli AM. Current treatment methods for postcatheterization pseudoaneurysms. J Vasc Interv Radiol 2003; 14:697–710. [CrossRef]
- La Perna L, Olin JW, Goines D, Childs MB, Ouriel K. Ultrasound-guided thrombin injection for the treatment of postcatheterization pseudoaneurysms. Circulation 2000; 102:2391–2395. [CrossRef]
- Badran MF, Gould DA, Sampson C, et al. Transluminal occlusion of a pseudoaneurysm arising from a thoracic aortic graft patch using catheter delivery of thrombin. J Vasc Interv Radiol 2003; 14:1201–1205. [CrossRef]
- Saad NE, Saad WE, Davies MG, Waldman DL, Fultz PJ, Rubens DJ. Pseudoaneurysms and the role of minimally invasive techniques in their management. Radiographics 2005;25 (Suppl 1):S173–189. [CrossRef]
- McConnell PI, Rehm J, Oltman DL, Lynch TG, Baxter BT. Thrombin injection for treating a subclavian artery pseudoaneurysm. Surgery 2000; 127:716–718. [CrossRef]
- Pastores SM, Marin ML, Veith FJ, Bakal CW, Kvetan V. Endovascular stented graft repair of a pseudoaneurysm of the subclavian artery caused by percutaneous internal jugular vein cannulation: case report. Am J Crit Care 1995; 4:472–475.
- Marin ML, Veith FJ, Panetta TF, et al. Transluminally placed endovascular stented graft repair for arterial trauma. J Vasc Surg 1994; 20:466– 473. [CrossRef]
- Herold J, Brucks S, Boenigk H, Said SM, Braun-Dullaeus RC. Ultrasound guided thrombin injection of pseudoaneurysm of the radial artery after percutaneous coronary intervention. Vasa 2011; 40:78–81. [CrossRef]
- Mazzaccaro D, Malacrida G, Occhiuto MT, Stegher S, Tealdi DG, Nano G. Endovascular treatment of iatrogenic axillary artery pseudoaneurysm under echographic control: a case report. J Cardiothorac Surg 2011; 6:78. [CrossRef]
- Yamashita Y, Kimura S, Kurisu K, Ueno Y. Successful treatment of iatrogenic subclavian artery pseudoaneurysm by ultrasound-guided thrombin injection. Ann Vasc Dis 2016; 9:108– 110. [CrossRef]

- Saydam O, Serefli D, Atay M, Sert C. Endovascular management of right subclavian artery pseudoaneurysm due to war injury in adolescent patient. Case Rep Vasc Med 2017; 2017:9030457. [CrossRef]
- Clark TW, Abraham RJ. Thrombin injection for treatment of brachial artery pseudoaneurysm at the site of a hemodialysis fistula: report of two patients. Cardiovasc Interv Radiol 2000; 23:396–400. [CrossRef]
- Patterson MC, Platt F. Therapy of Niemann-Pick disease, type C. Biochim Biophys Acta 2004; 1685:77–82. [CrossRef]
- Kang SS, Labropoulos N, Mansour MA, et al. Expanded indications for ultrasound-guided thrombin injection of pseudoaneurysms. J Vasc Surg 2000; 31:289–298. [CrossRef]
- D'Achille A, Sebben RA, Davies RP. Percutaneous ultrasound-guided thrombin injection for coagulation of post-traumatic pseudoaneurysms. Australas Radiol 2001; 45:218–221. [CrossRef]
- Liou M, Tung F, Kanei Y, Kwan T. Treatment of radial artery pseudoaneurysm using a novel compression device. J Invasive Cardiol 2010; 22:293–295.
- Raju S, Carner DV. Brachial plexus compression: complication of delayed recognition of arterial injuries of the shoulder girdle. Arch Surg 1981; 116:175–178. [CrossRef]
- O'Leary MR. Subclavian artery false aneurysm associated with brachial plexus palsy: a complication of parenteral drug addiction. Am J Emerg Med 1990; 8:129–133. [CrossRef]
- Hansky B, Murray E, Minami K, Korfer R. Delayed brachial plexus paralysis due to subclavian pseudoaneurysm after clavicular fracture. Eur J Cardiothorac Surg 1993;7:497–498. [CrossRef]
- Doyle BJ, Ting HH, Bell MR, et al. Major femoral bleeding complications after percutaneous coronary intervention: incidence, predictors, and impact on long-term survival among 17,901 patients treated at the Mayo Clinic from 1994 to 2005. JACC Cardiovasc Interv 2008; 1:202–209. [CrossRef]
- Uhlemann M, Mobius-Winkler S, Mende M, et al. The Leipzig prospective vascular ultrasound registry in radial artery catheterization: impact of sheath size on vascular complications. JACC Cardiovasc Interv 2012; 5:36–43. [CrossRef]

- Berry C, Kelly J, Cobbe SM, Eteiba H. Comparison of femoral bleeding complications after coronary angiography versus percutaneous coronary intervention. Am J Cardiol 2004; 94:361–363. [CrossRef]
- Steinfeldt T, Nimphius W, Werner T, et al. Nerve injury by needle nerve perforation in regional anaesthesia: does size matter? Brit J Anaesth 2010; 104:245–253. [CrossRef]
- Scopel GP, Marques Faria JC, Orpheu SC, Alves HR, Dellon AL, Ferreira MC. Intraneural hematoma with extrinsic compression: experimental study in rats and therapeutic options. J Reconstr Microsurg 2007; 23:275–281. [CrossRef]
- Lundborg G, Myers R, Powell H. Nerve compression injury and increased endoneurial fluid pressure: a "miniature compartment syndrome". J Neurol Neurosurg Psychiatry 1983; 46:1119–1124. [CrossRef]
- 100. Komiyama M, Nakajima H, Nishikawa M, Yasui T. Brachial plexus and supraclavicular nerve injury caused by manual carotid compression for spontaneous carotid-cavernous sinus fistula. Surg Neurol 1999; 52:306–309. [CrossRef]
- 101. Ganchi PA, Wilhelmi BJ, Fujita K, Lee WP. Ruptured pseudoaneurysm complicating an infected radial artery catheter: case report and review of the literature. Ann Plast Surg 2001; 46:647–650. [CrossRef]
- 102. Tsao JW, Neymark E, Gooding GA. Radial artery mycotic pseudoaneurysm: an unusual complication of catheterization. J Clin Ultrasound 2000; 28:414–416.